Pathological Basis of Root Canal Restoration

Using Calcium Hydroxide Paste

Toshiyuki Kawakami

Editor



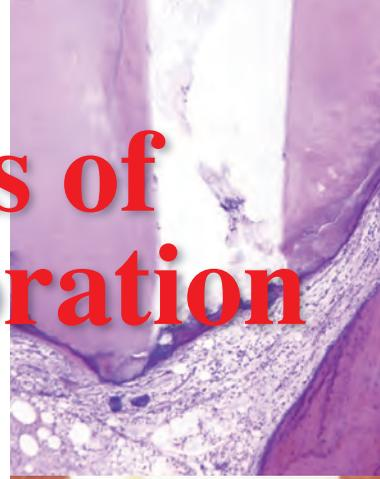

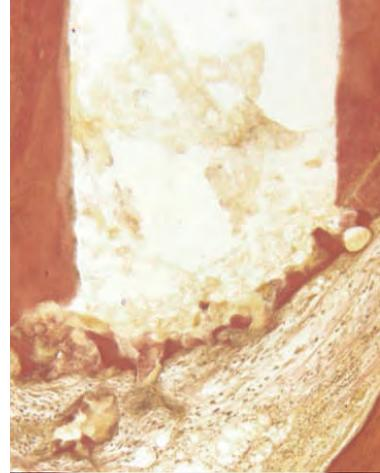

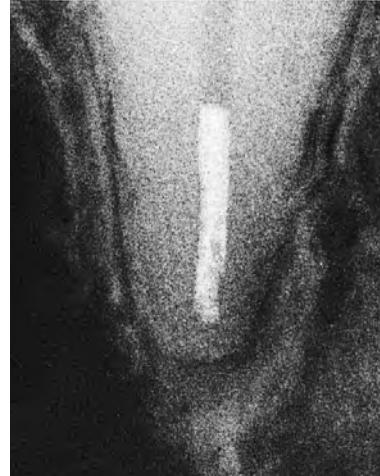

IDP